1 Level: L5-S1

Fang Plate®, Cottonmouth® (ALIF) Cage & Diamondback® Pedicle Screw System

40 y/o WF with DDD and Recurrent Disk Herniation



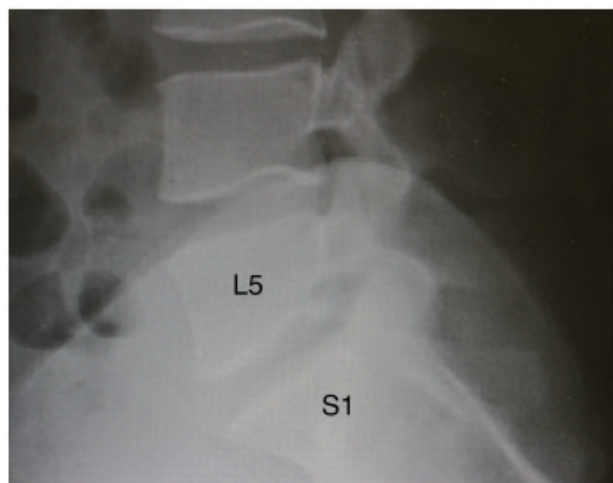

Pre-Op



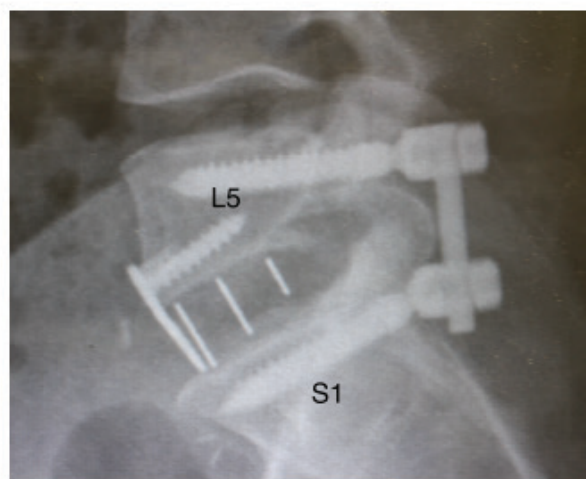

3-month Post-Op X-ray



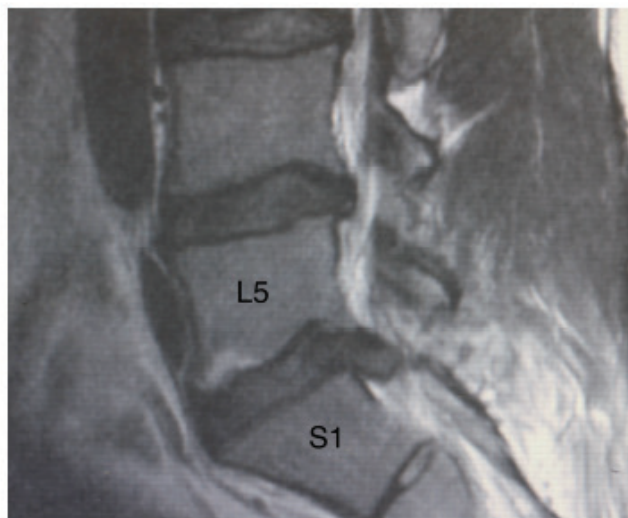

Pre-Op MRI



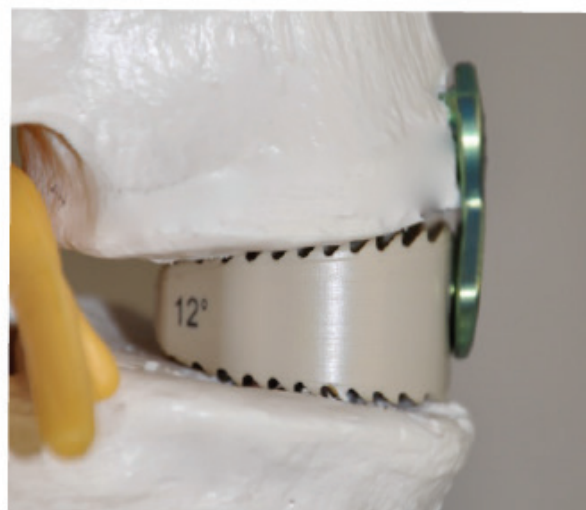

Model side view showing Fang Plate® and Cottonmouth® (ALIF)

1 Level: L4-L5

Fang Plate®, Cottonmouth® (ALIF) Cage & Diamondback® Pedicle Screw System and Boa Constrictor® Cross Link

54 y/o WF with Degenerative Spondylolisthesis



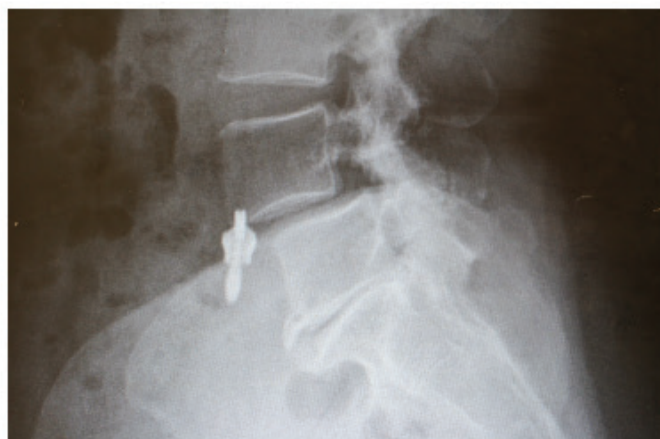

Pre-Op



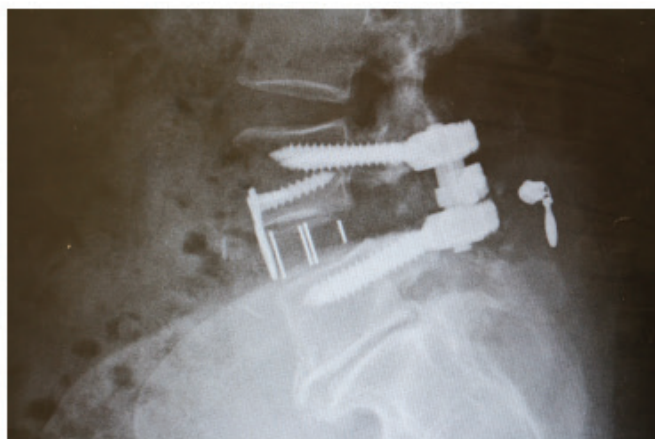

Post-Op X-ray



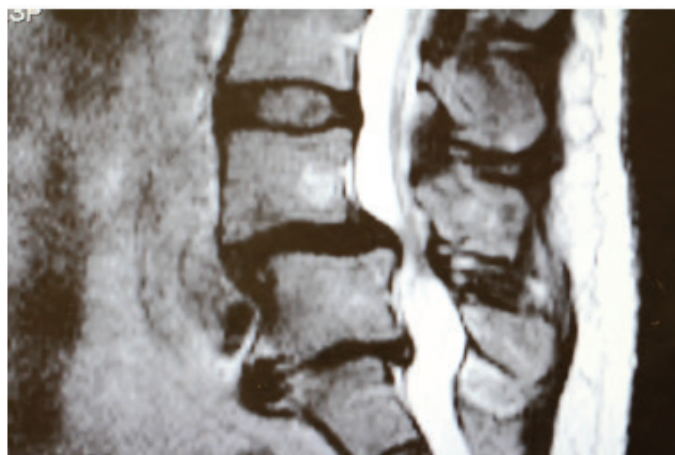

Pre-Op MRI

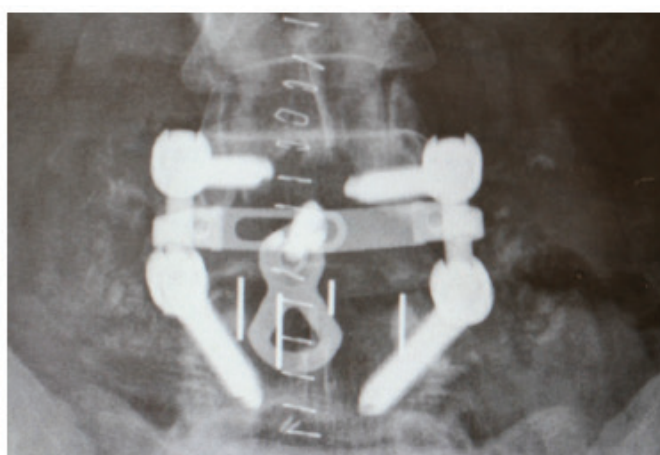

Post-Op X-ray AP

2 Level: L4-L5, L5-S1

Fang Plate®, Cottonmouth® (ALIF) Cage & Diamondback® Pedicle Screw System and Boa Constrictor® Cross Link

45 y/o WF with Diskogenic Lumbar Pain & Radiculopathy



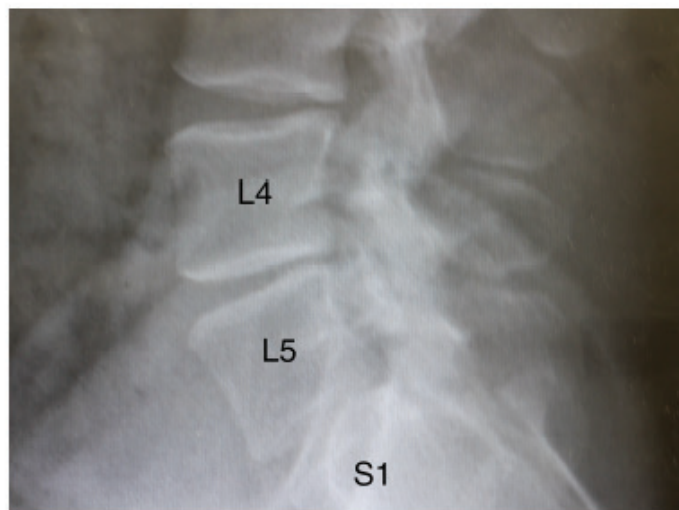

Pre-Op



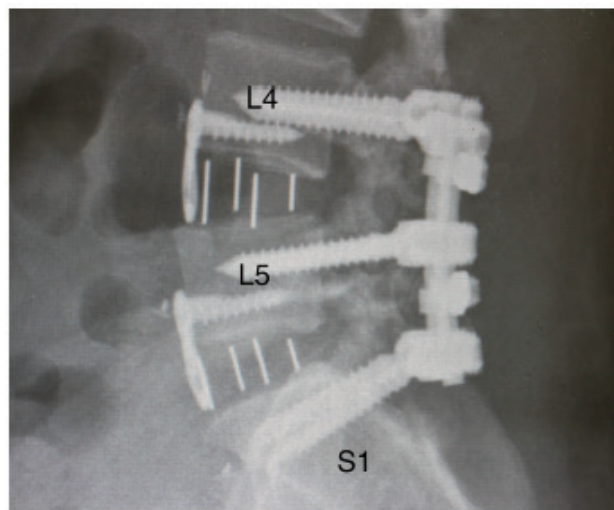

6-month Post-Op X-ray



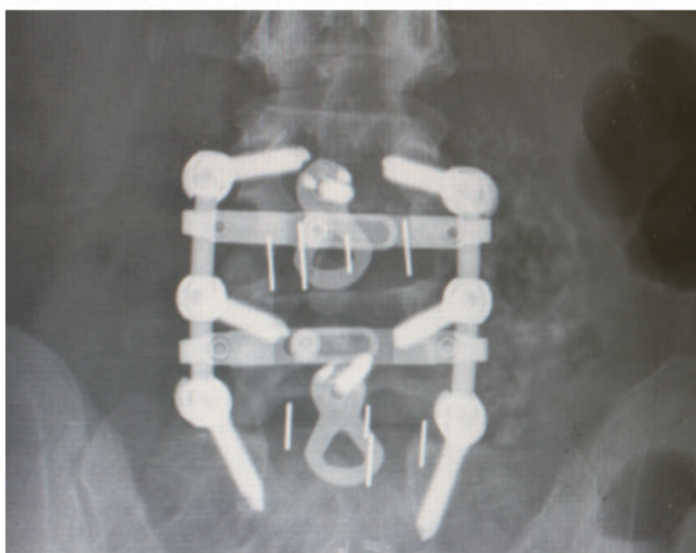

6-month Post-Op X-ray AP

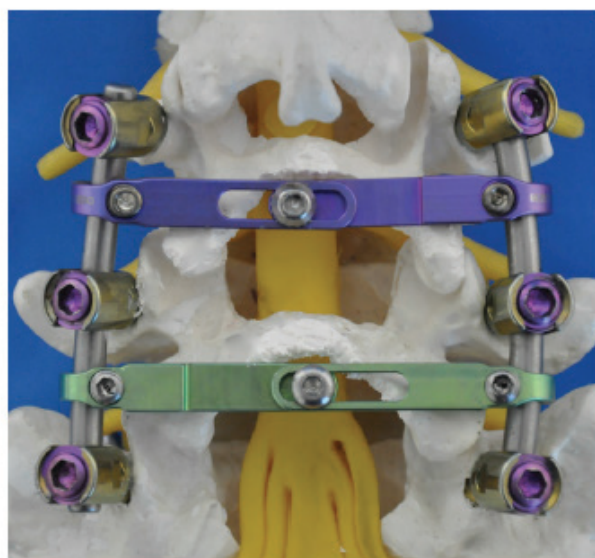

AP model view

2 Level: L3-L4, L4-L5

Fang Plate®, Cottonmouth® (ALIF) Cage & Diamondback® Pedicle Screw System and Boa Constrictor® Cross Link

50 y/o WM with DDD and Stenosis



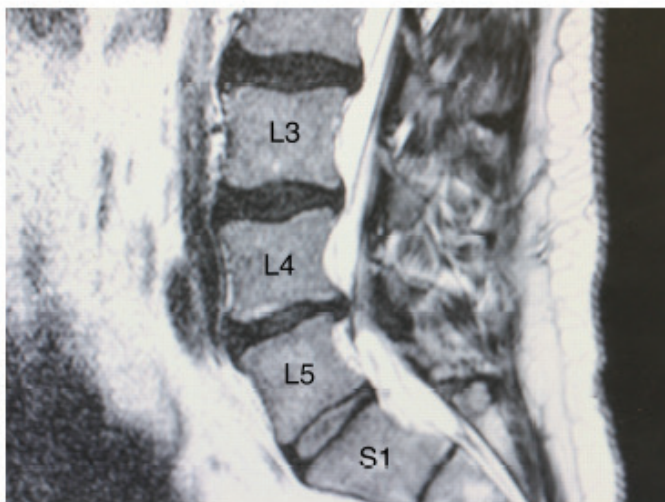

Pre-Op MRI



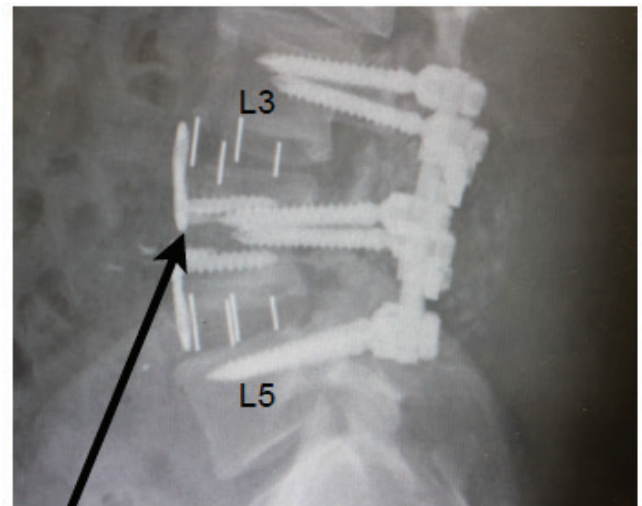

*Fang Plate® placed per vascular anatomy



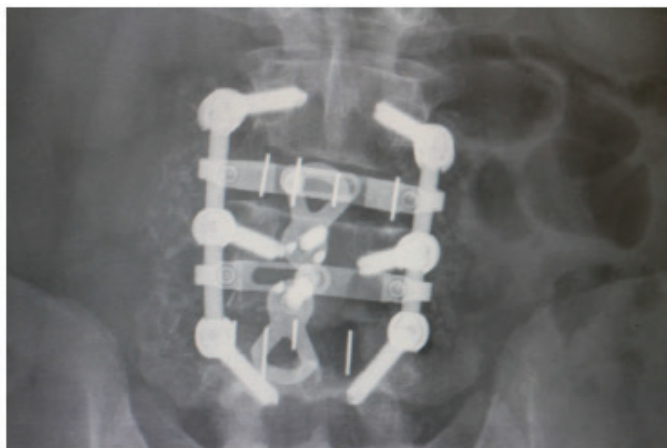

6-month Post-Op X-ray
AP



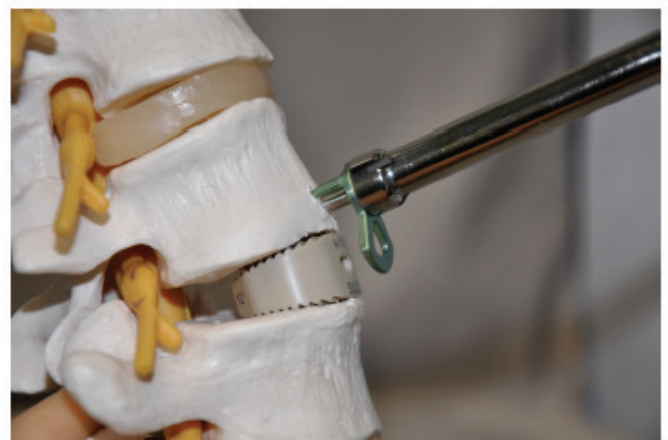

Model view of
Fang Plate®